



SAMPLE BRONCHOSCOPY REPORT

Table with 8 columns: PATIENT NAME, PATIENT ID, DOB, AGE, SEX, EXAM DATE, PHYSICIAN, REFERRAL. Row 1: Mickey W Mouse, MICMOU000, 12/5/1901, 114, M, 01-18-2016, John Hart, M.D., Kevin W Smith, M.D.

INDICATION : Cough - R05
CONSENT : Consent obtained before the procedure. It's indications and potential complications and alternatives were discussed with the patient. The patient read and signed the provided consent form. The consent form was witnessed by the assisting nurse.
PREPARATION : EKG pulse, blood pressure and oxygen saturation monitored.
INSTRUMENT : Olympus BF-3C40 Fiber Optic Bronchoscope
ANESTHESIA : Versed 2 mg IV
Demerol 100 mg IV
PROCEDURE : The bronchoscope will be inserted through the nose or mouth. The scope will be passed down the throat and into the lungs. The images and the scope may be used to remove a small tissue sample. If a foreign body is present, it may be removed through the scope. If a lavage is planned, a water solution may be used to wash an area. The solution is then removed and sent to a lab for examination.

FINDINGS

Nose : Narrow nasal passage
Pharynx : Lymphoid hyperplasia
Larynx : Normal
Vocal Cords : Normal vocal cords motility
Trachea : Expiratory collapse of lower trachea
Main Carina : Normal

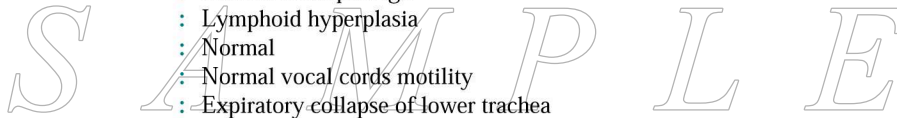

BRONCHIAL TREE

Left Lung - Left Main Stem : Normal
Left Lower Lobe : Secretions
Left Upper Lobe : Thick mucous plugs
Right Lung - Right Main Stem : Normal
Right Upper Lobe : Secretions
Middle Lobe : Normal

COMMENTS : Microbiology positive for S. Pneumoniae as predominate organism with H. Influenza also identified in one of the two samples. Both are pan-sensitive.

Cytology positive for prominent neutrophils with some macrophages-likely lipid laden based on secondary review, but no eosinophils.

IMPRESSION : Lymphoid hyperplasia of pharynx
Mucopurulent chronic bronchitis - J41.1
Congenital tracheomalacia - Q32.0

PLAN : Cefdinir 250 twice daily for 3 weeks
Follow up in office in 2 weeks

CPT CODES : 31624 - Bronchoscopy with bronchial lavage

This report has been reviewed by attending physician

Electronic Signature: John Hart, MD

Date: 1/19/2016 2:57:26 PM

John Hart, M.D.

